

Bonopty®

Penetration of 8 mm cortical bone

Case history

Seventy-five year old man with a suspected metastasis in the femoral shaft.

Biopsy details

Penetration of the 8mm thick, cortical bone was achieved by manually drilling with the Bonopty® Drill. The drill was then exchanged for the Bonopty® Biopsy Cannula which was used to obtain two samples in the bone marrow, through the anchored Bonopty® Penetration Cannula.

Analysis of the samples

Histologic examination of these samples revealed metastatic bone marrow involvement.

Comments

The intact, thick cortical bone was easily penetrated with the eccentric drill using only finger-tip force.



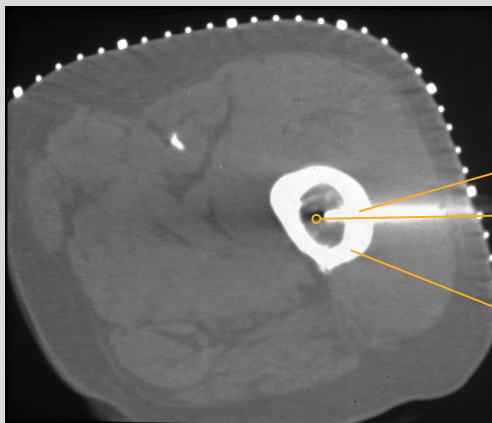

CT scan of the femur

The anchored Bonopty® Penetration Cannula

Samples obtained with the Bonopty® Biopsy Cannula

8 mm thick cortical bone

Acknowledgements:
Courtesy of Dr K. Gunnar O. Åström and Dr K. Håkan Ahlström, Uppsala University Hospital.

Bonopty® is a registered trademark of AprioMed AB, Sweden.